

Basic Anatomy for MSK Ultrasound of the Carpus and Digits

Diagnostic Mindset

Thanks to www.imaios.com



Giliola Spattini
DVM, PhD, DECVDI



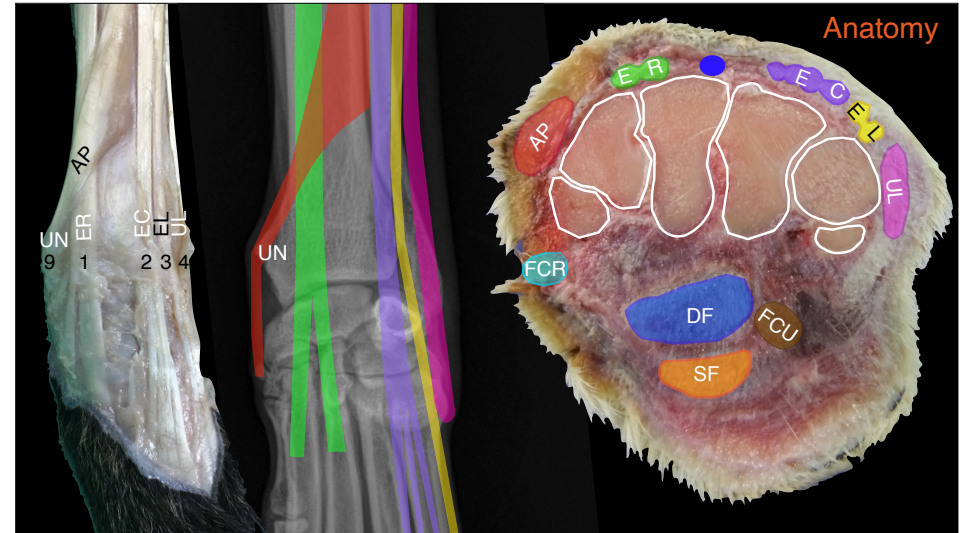

Legenda

- Abductor pollicis
- Extensor carpi radialis
- Extensor digitorum communis
- Extensor digitorum lateralis
- Flexor carpi ulnaris
- Deep digital flexor
- Superficial digital flexor
- Flexor carpi radialis

