

Radiologia di altre patologie gastriche



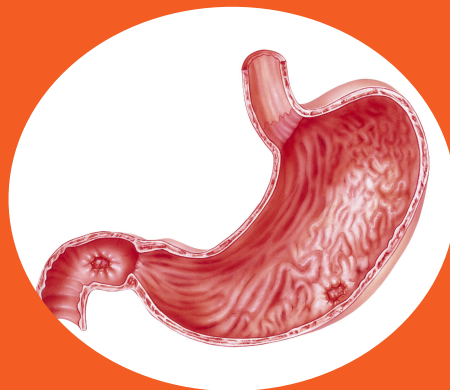

Thank to www.imaio.com
Thank to Maria Grazia Entani

Giliola Spattini
DVM, PhD, DECVDI

Rocky, Mongrel, MN, 13 years

Stiff gait

The owner is concern for
back pain

Tense abdomen on PE



Rocky
MN, 13 years



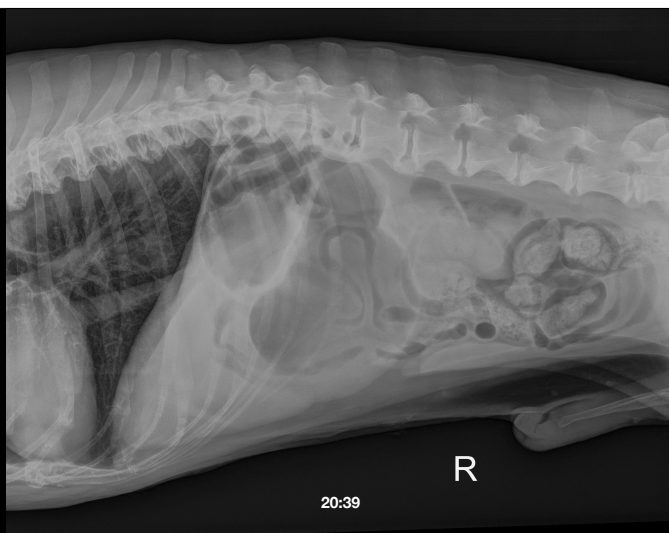

20:39

Rocky
MN, 13 years

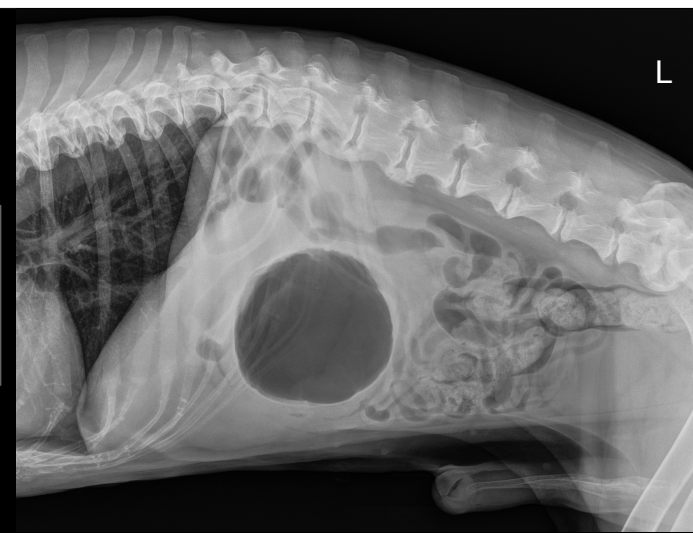

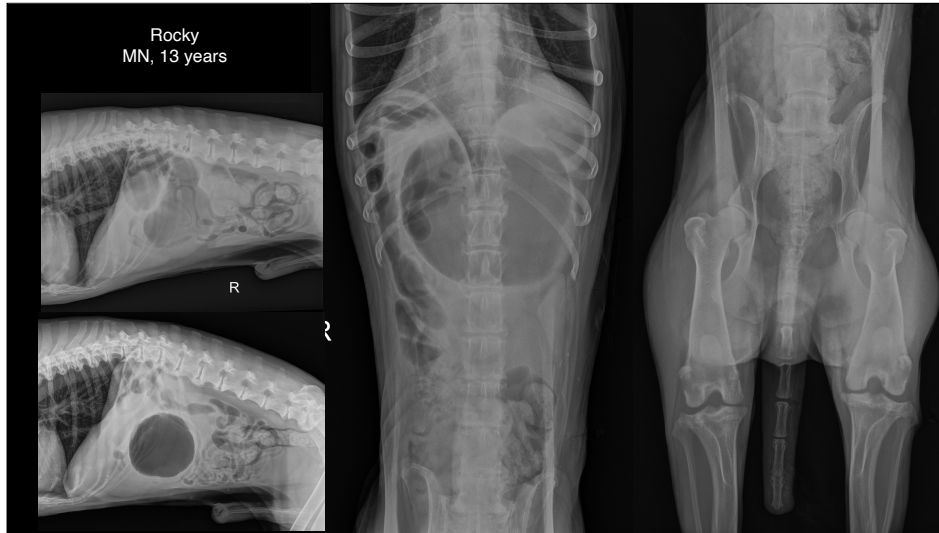

Rocky, Mongrel, MN, 13 years

Radiographic diagnoses:

- Multiple sites of chronic thoracolumbar spondyloses
- Ventral displacement of the fundus
- Dorsal displacement of the pylorus











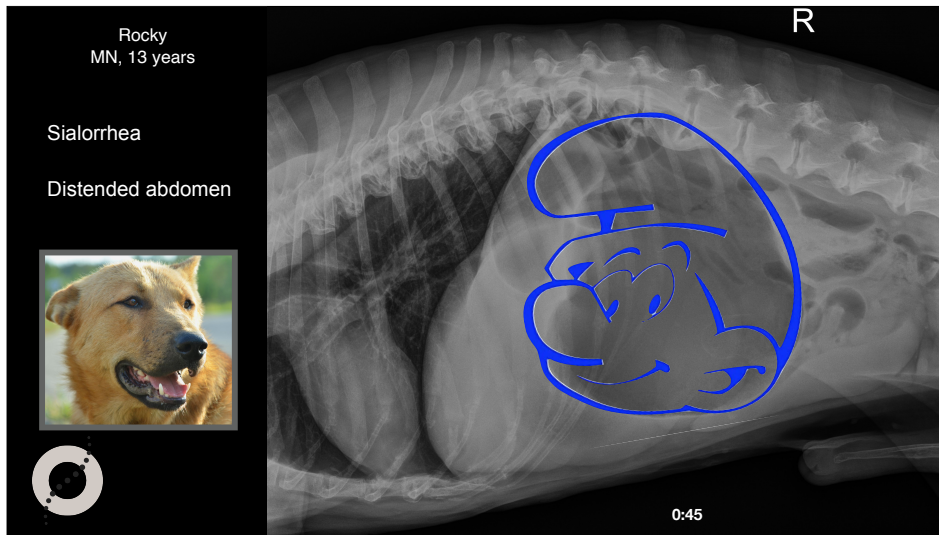

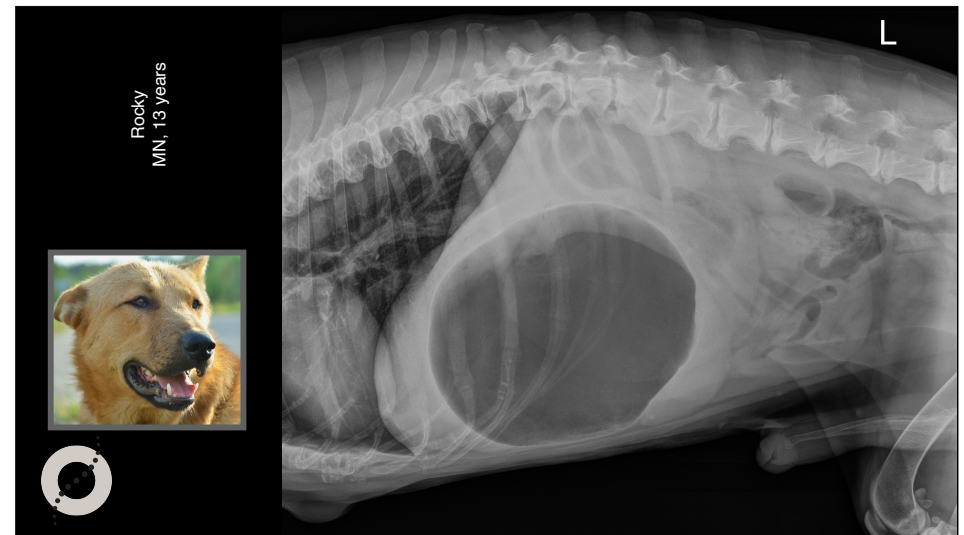

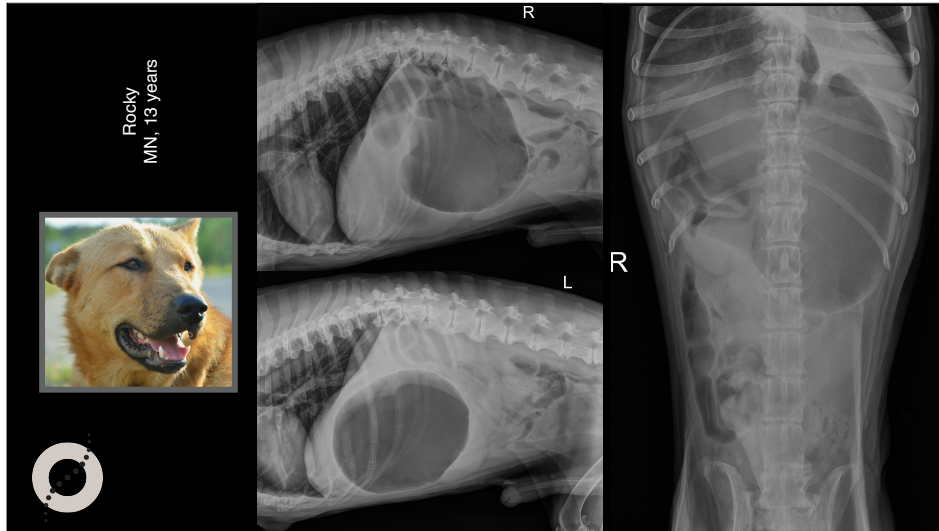

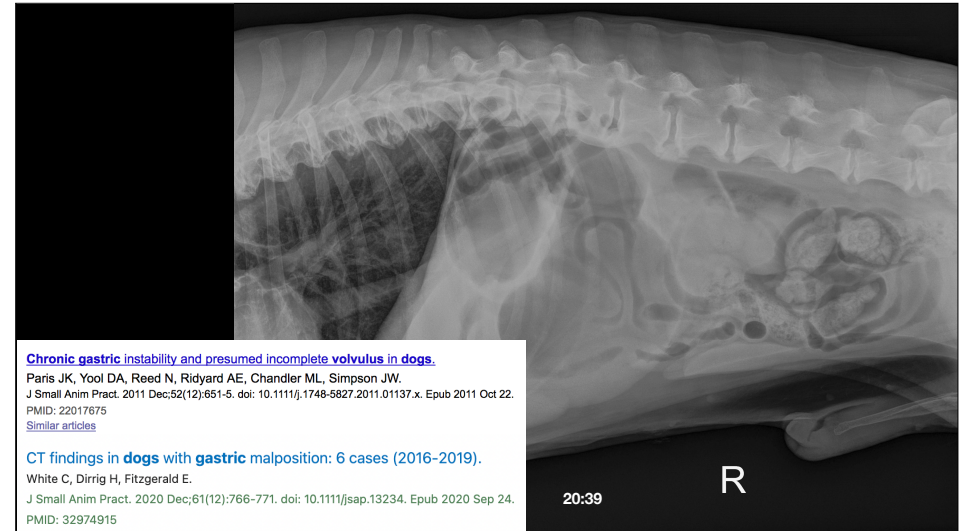

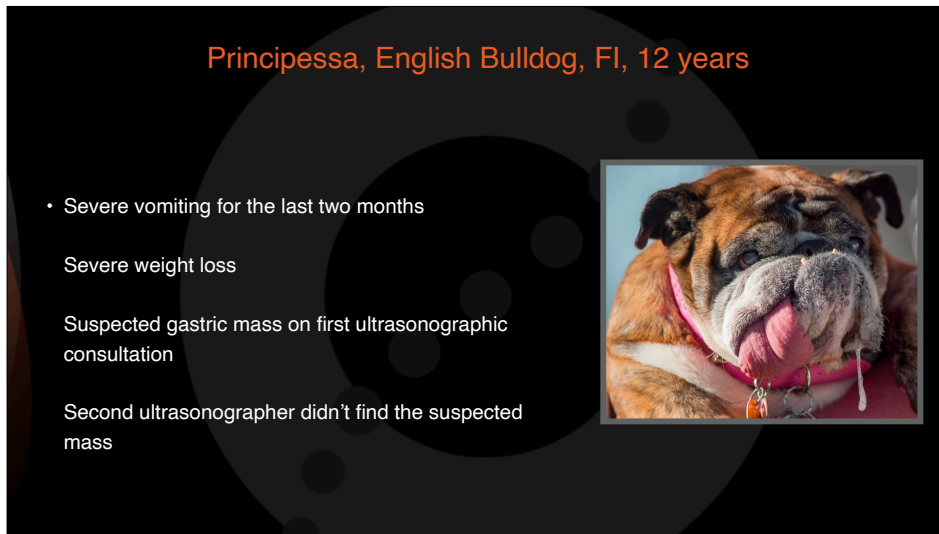

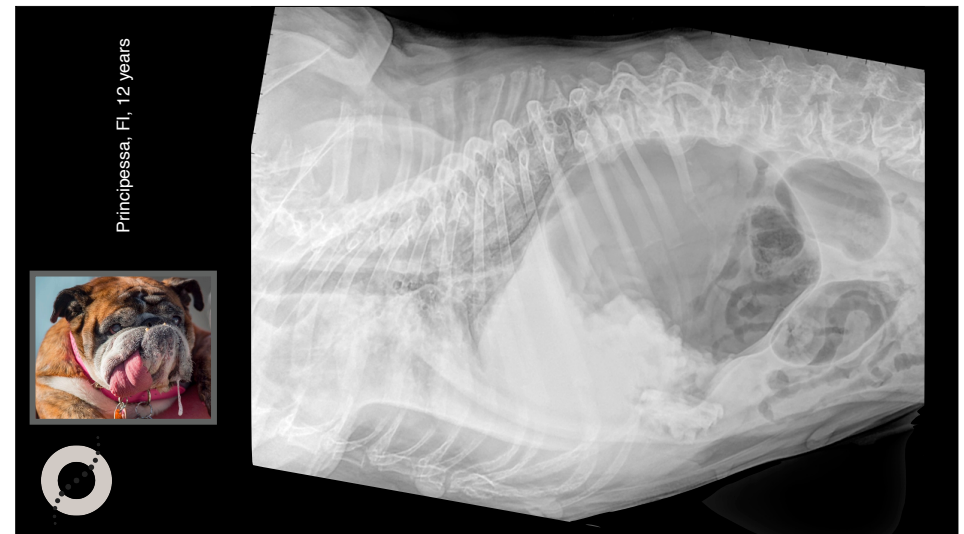

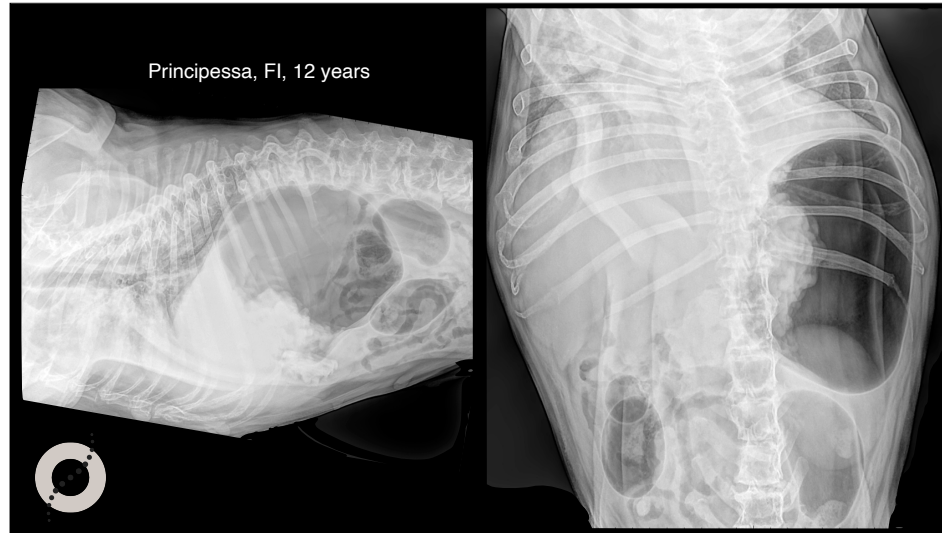

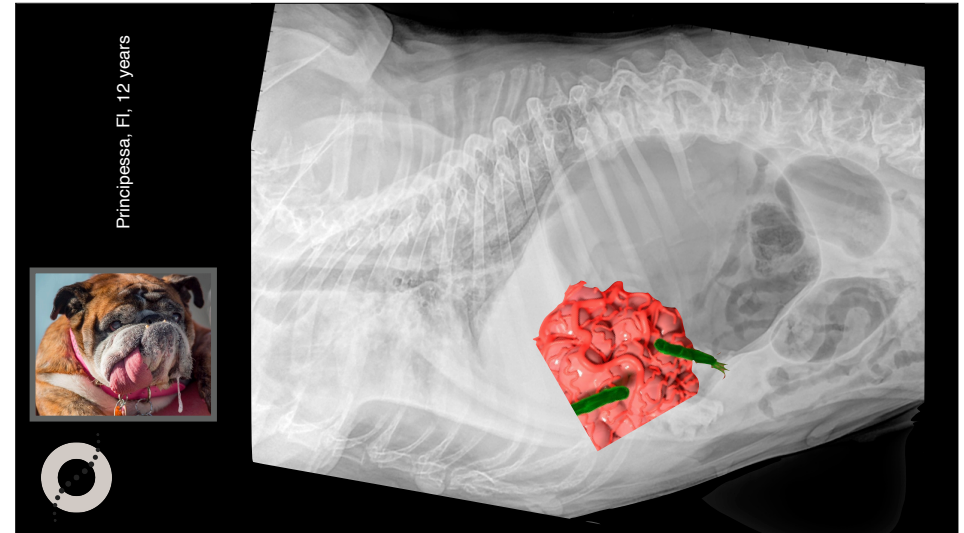

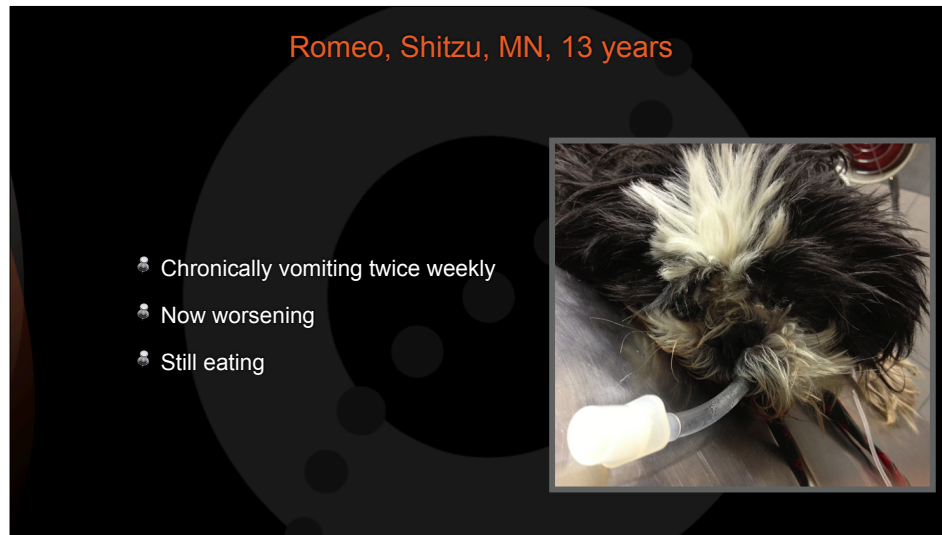

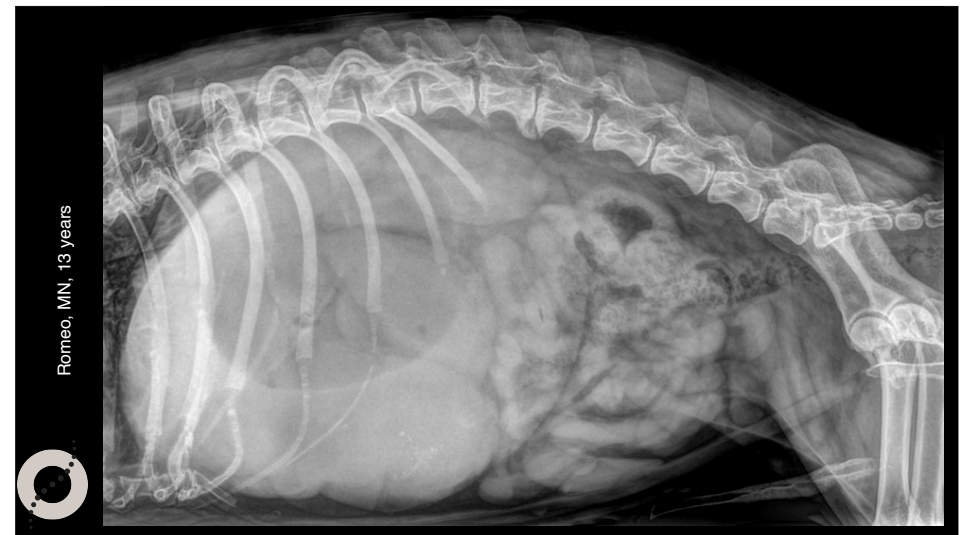

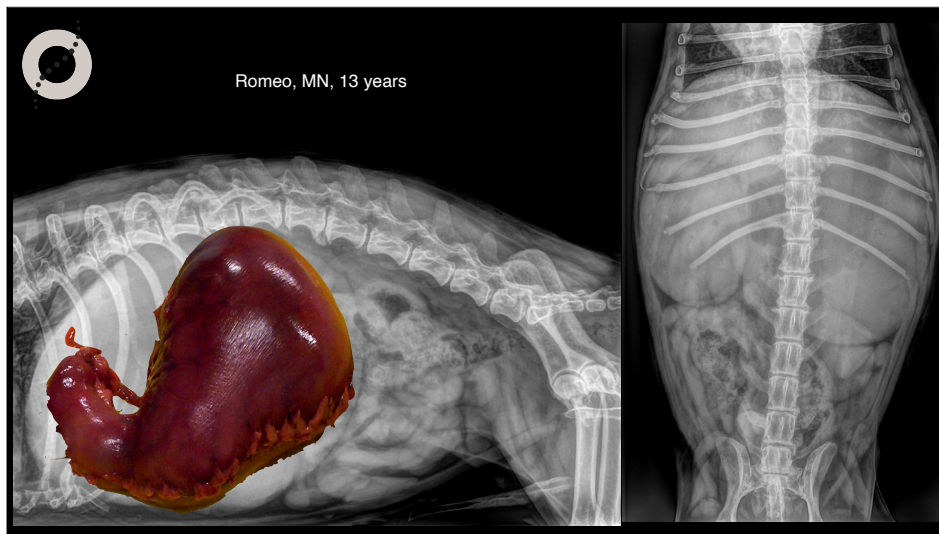

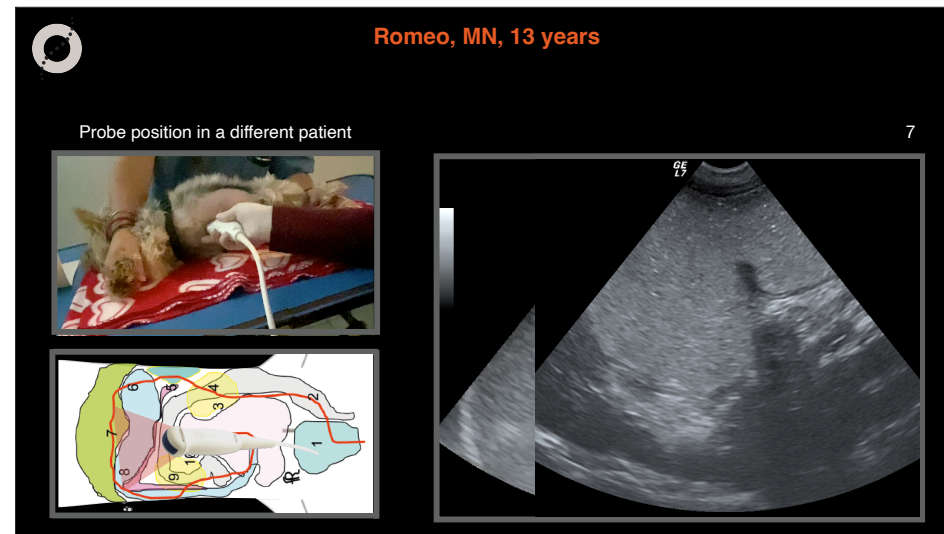

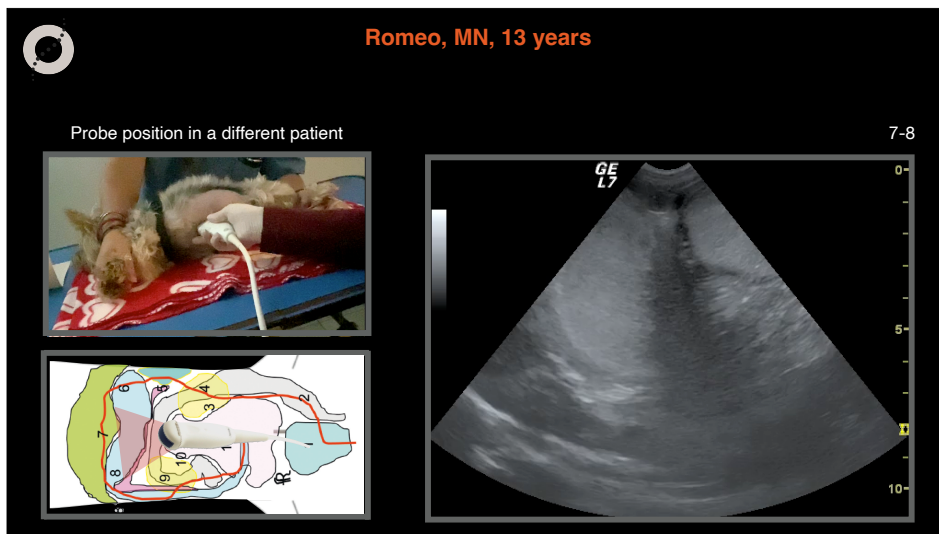

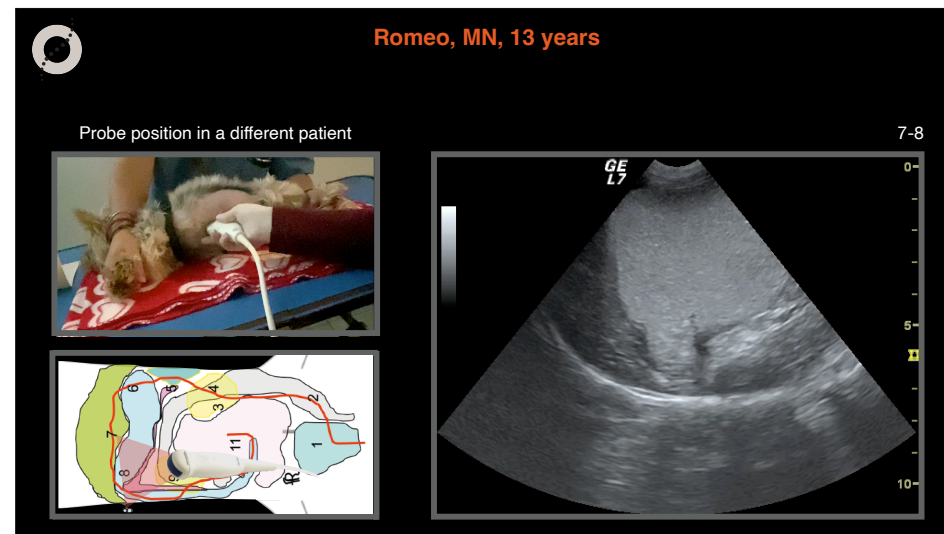

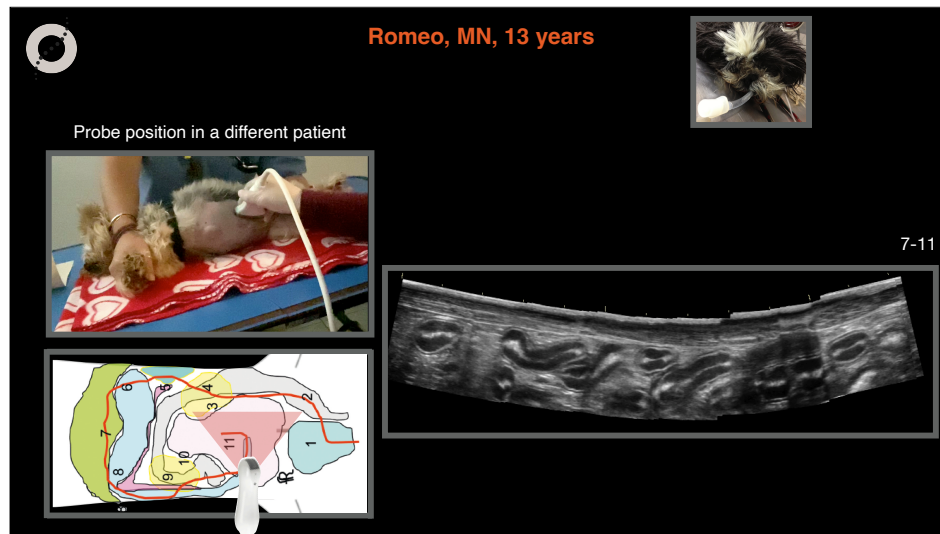

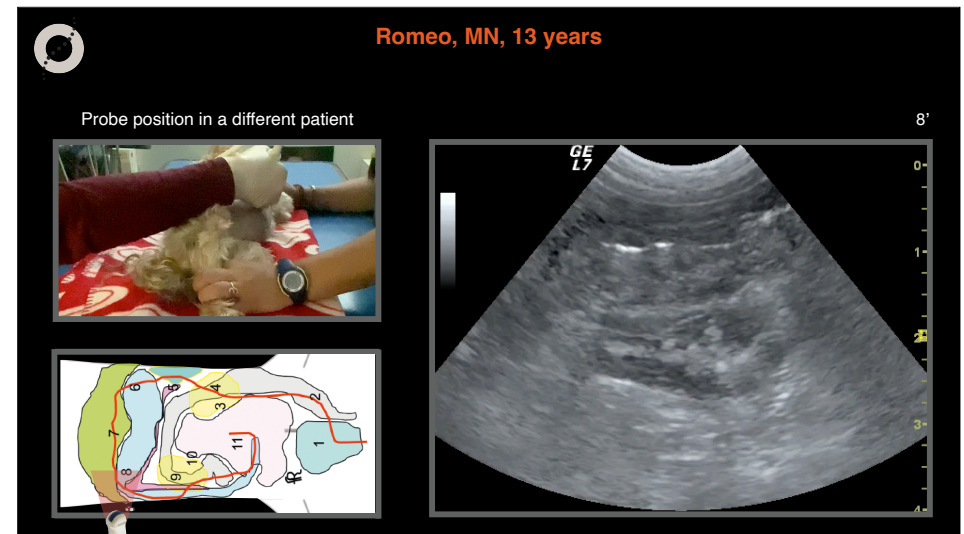

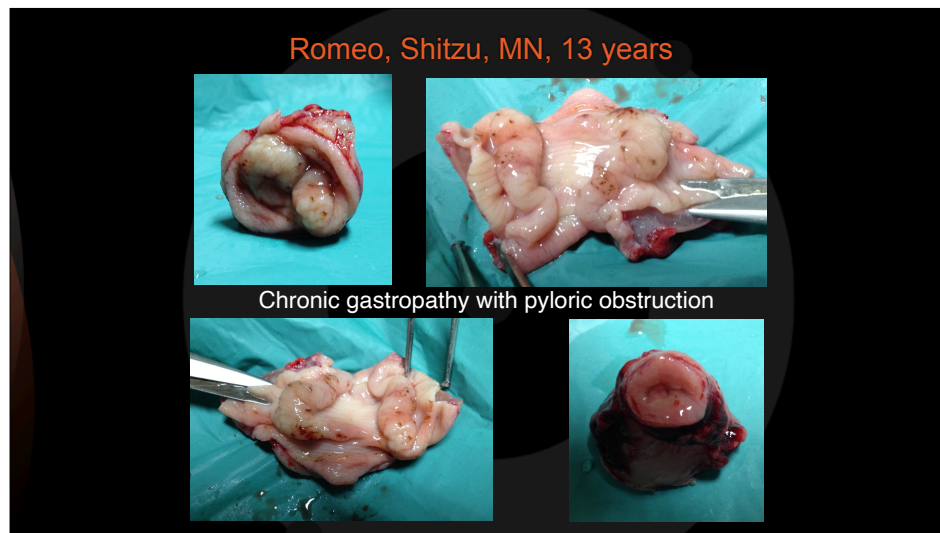

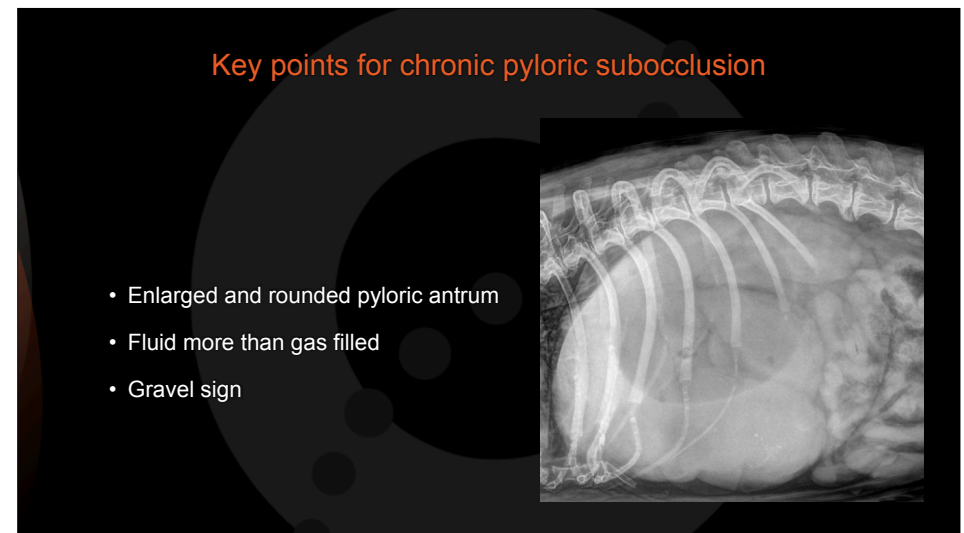

Hermes, Australian Shepherd, MN, 6 years

- Vomiting for three days
- Reduced appetite
- Drinks but then vomits bile

Hermes, MN,
6 years

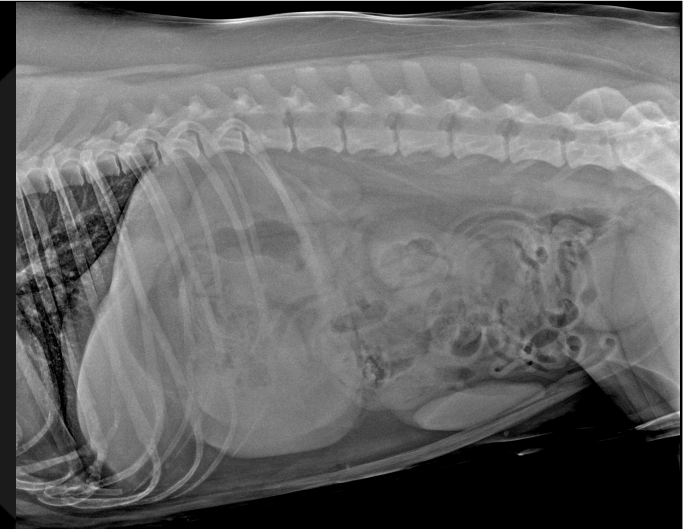

Hermes, MN,
6 years

Is there a GE occlusion?



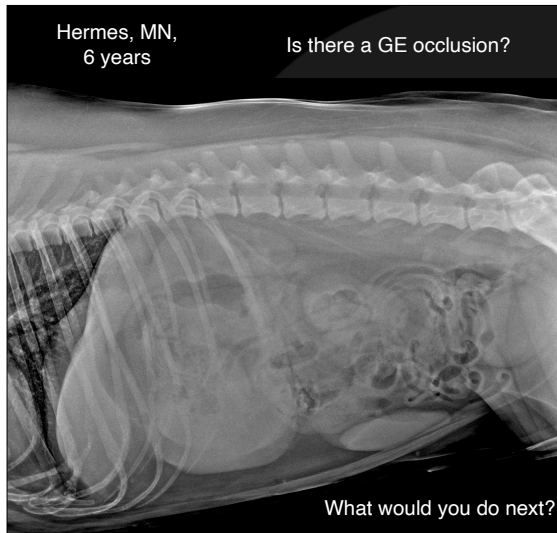

What would you do next?



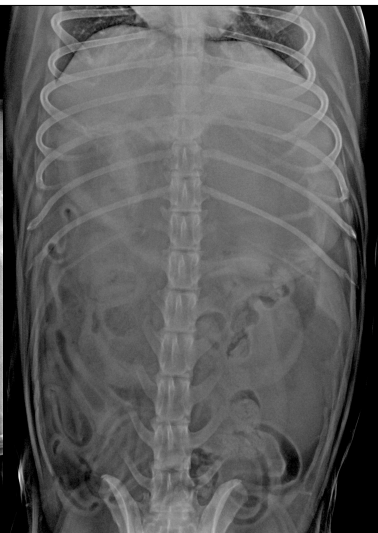

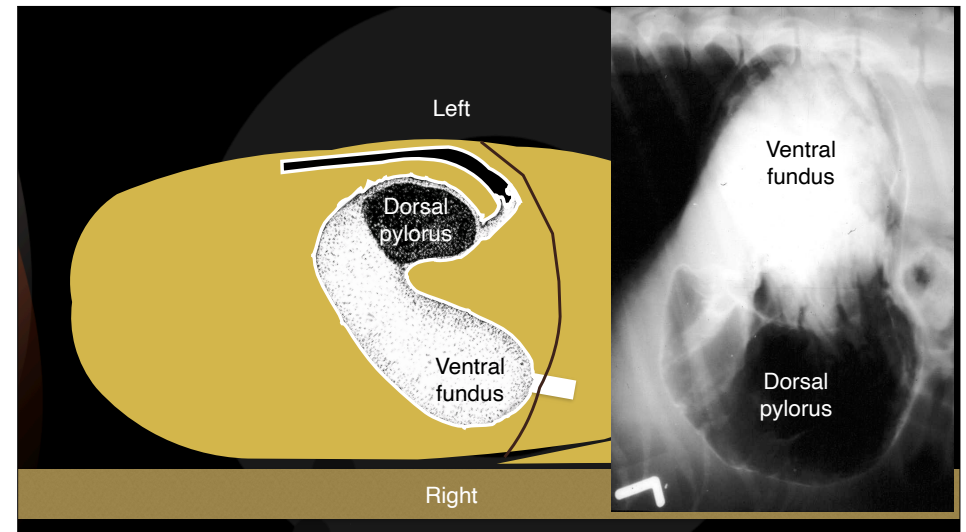

Hermes, MN,
6 years



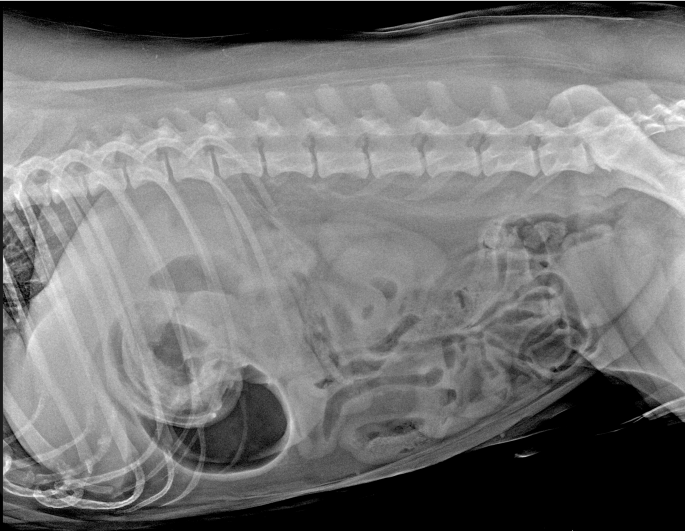

Thank you



Diagnostic Mindset

www.diagnosticmindset.com