

Basic Anatomy for MSK Ultrasound of the Shoulder and the Elbow



Diagnostic Mindset

Thanks to www.imaos.com



Giliola Spattini
DVM, PhD, DECVDI

Gross anatomy of the shoulder

- Deltoides
- Infraspinatus
- Teres Major
- Triceps
- Supraspinatus
- BB
- Teres Minor

Gross anatomy of the shoulder

- Deltoides
- Infraspinatus
- Teres Major
- Triceps
- Supraspinatus
- BB
- Teres Minor

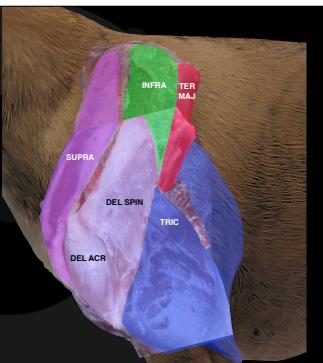

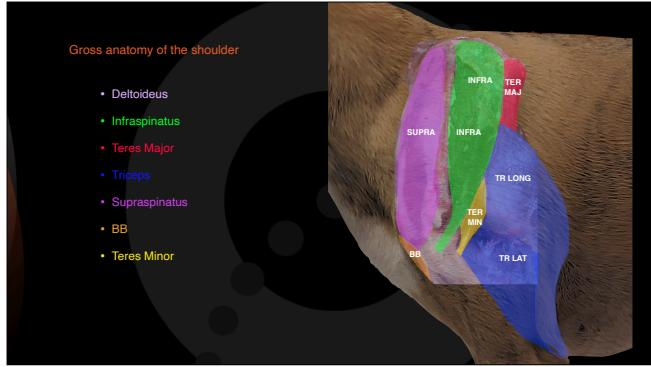

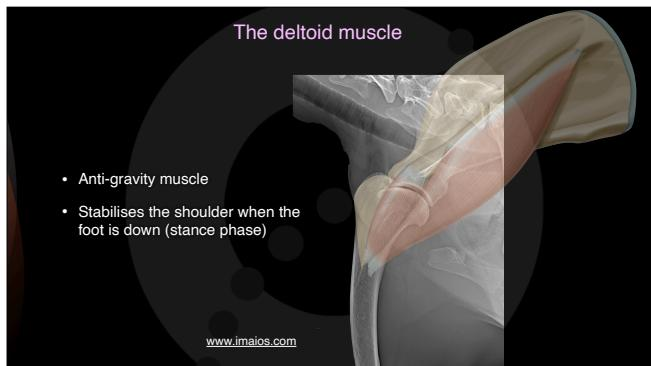

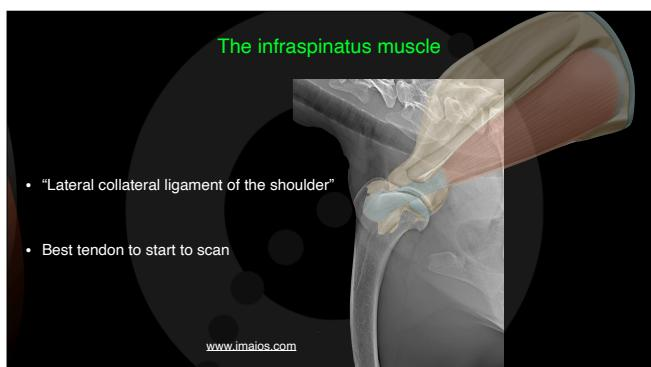

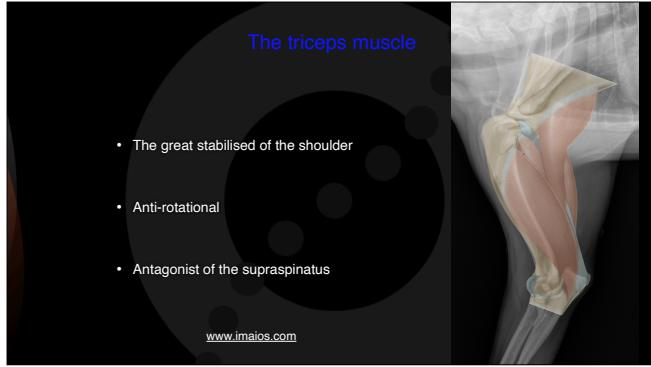

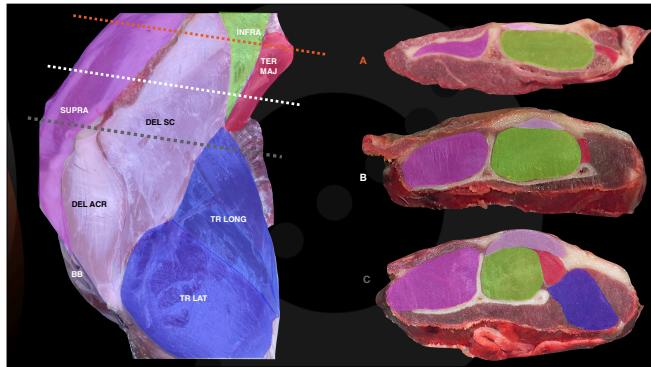

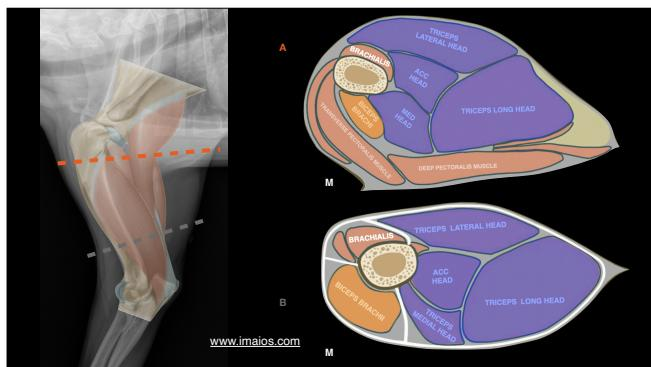

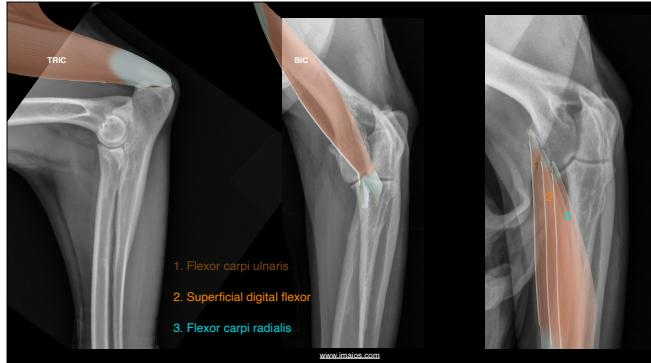

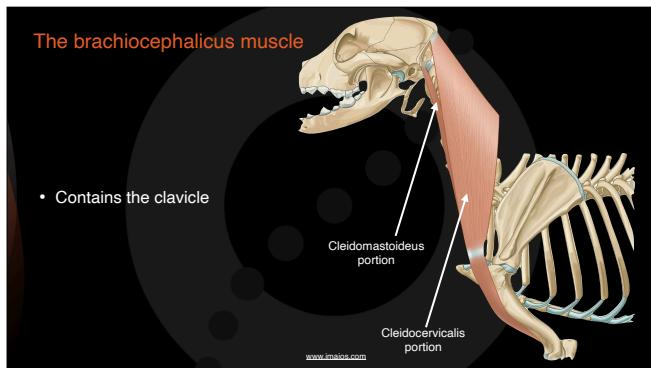

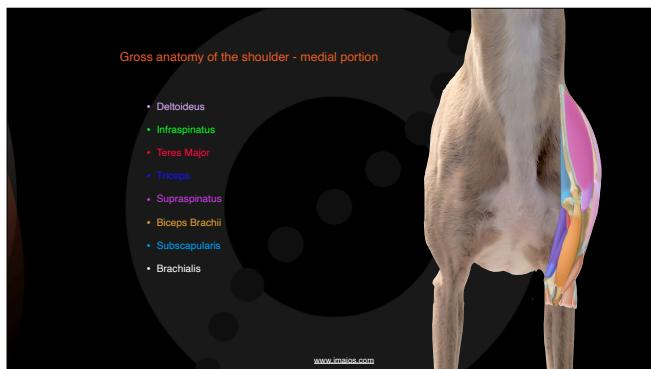

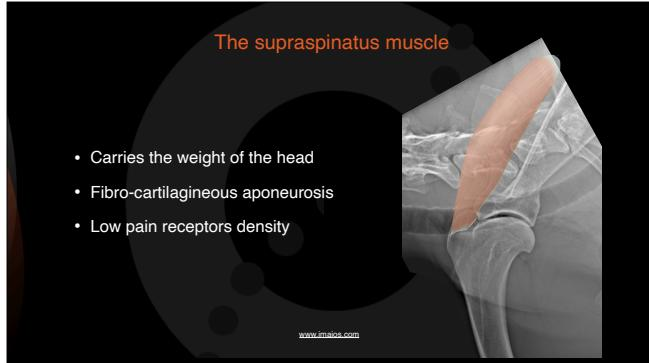

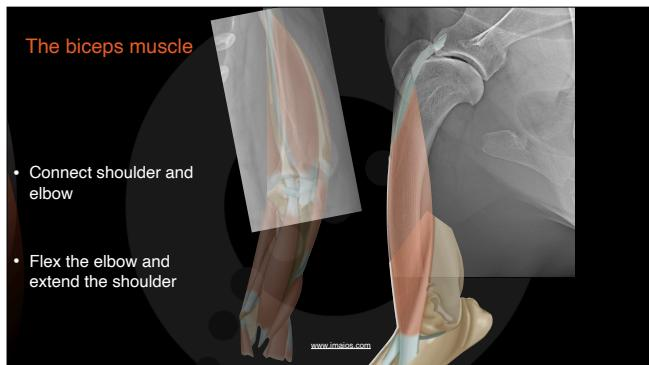

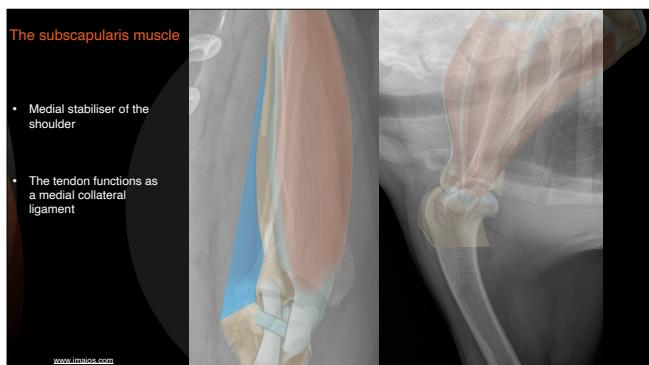

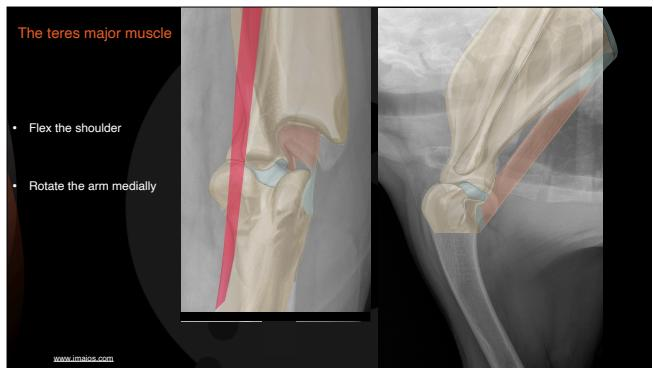

Thank you



www.diagnosticmindset.com