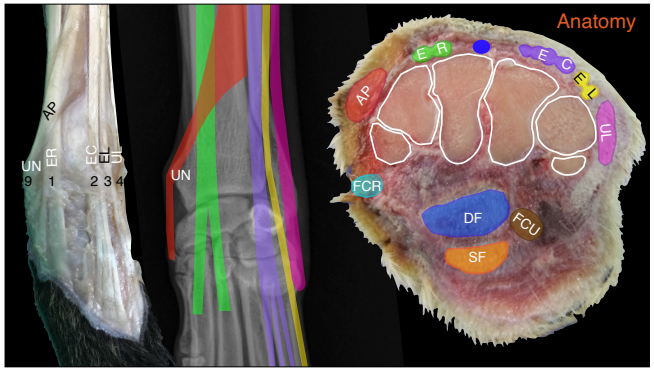
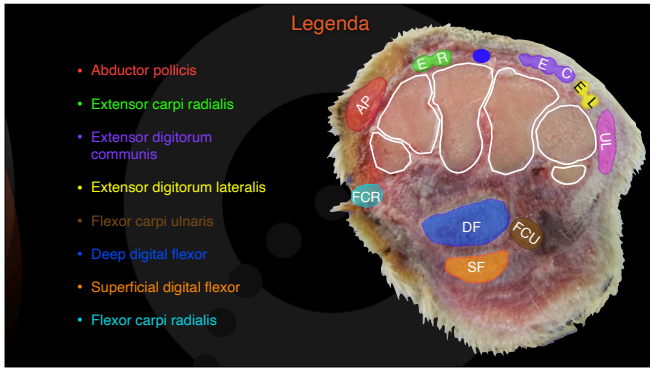
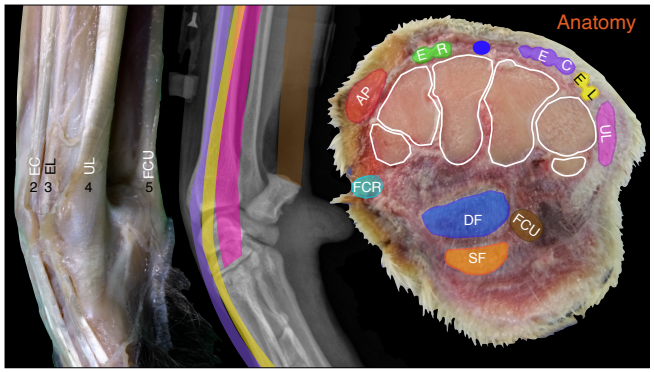
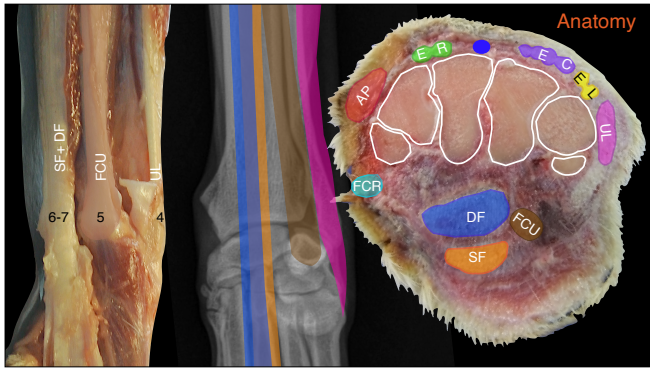
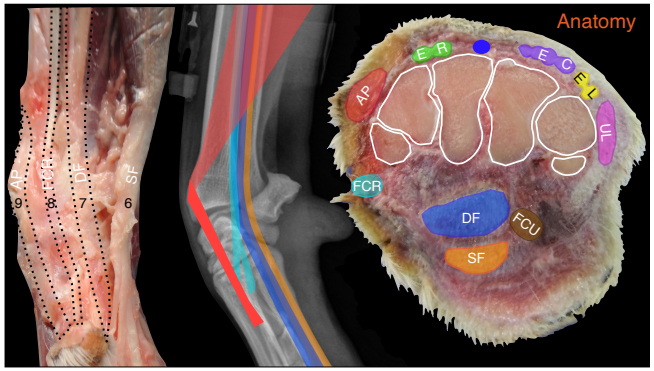

Basic Anatomy for MSK Ultrasound of the Carpus and Digits
Diagnostic Mindset
Thanks to www.imaios.com
Giliola Spattini
DVM, PhD, DECVDI

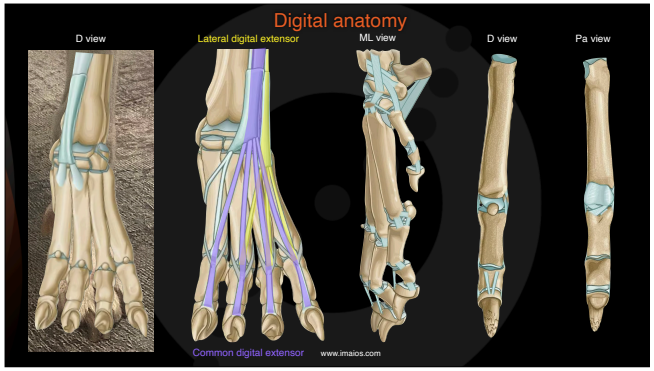

Anatomy
AP
UN
ER
EC
EL
UL
FCR
DF
FCU
SF

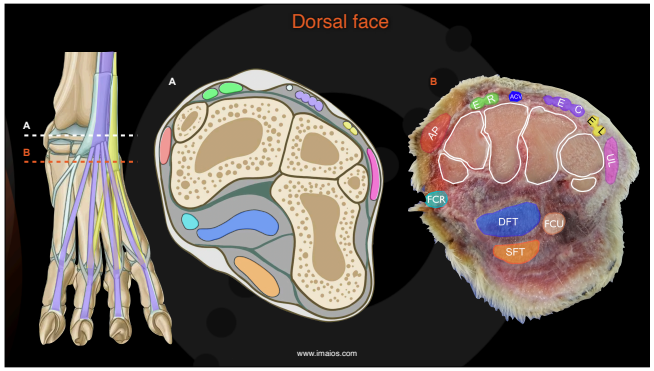

Legenda
Abductor pollicis
Extensor carpi radialis
Extensor digitorum communis
Extensor digitorum lateralis
Flexor carpi ulnaris
Deep digital flexor
Superficial digital flexor
Flexor carpi radialis
AP
ER
EC
EL
UL
FCR
DF
FCU
SF

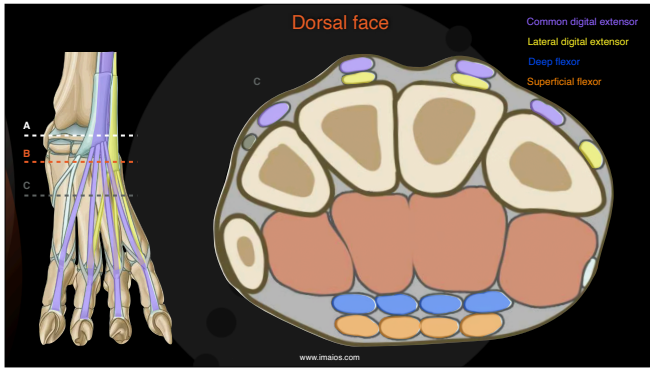

Anatomy
EC
EL
UL
FCU
2
3
4
5
E
R
E
C
E
L
UL
AP
FCR
DF
FCU
SF

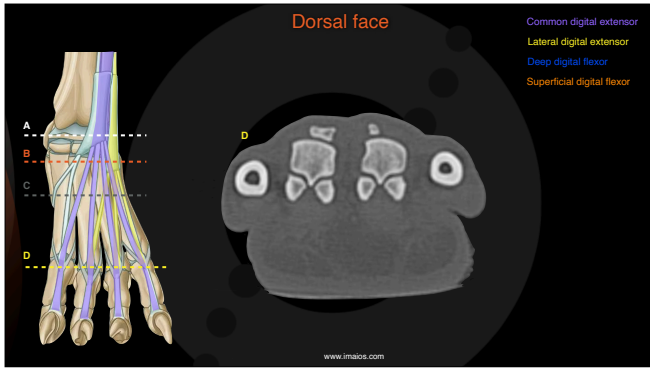

Anatomy
SF+DF
FCU
UL
6-7
5
4
E
R
E
C
E
L
UL
AP
FCR
DF
FCU
SF

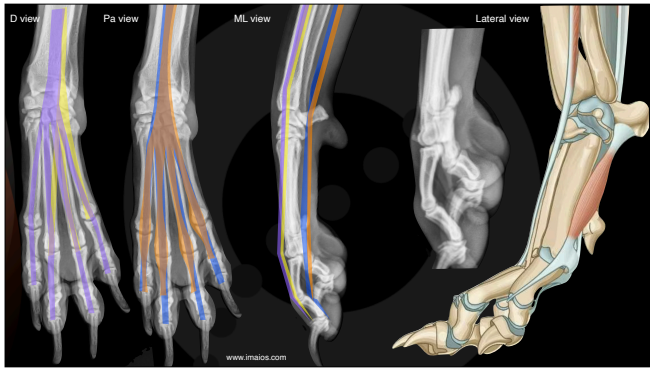

Anatomy
FCR
DF
SF
9
8
7
6
E
R
E
C
E
L
UL
AP
FCR
DF
FCU
SF

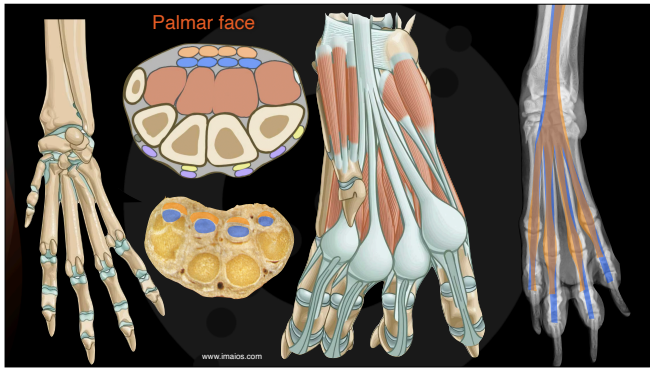

Digital anatomy
D view
Lateral digital extensor
ML view
D view
Pa view
Common digital extensor
www.imaios.com

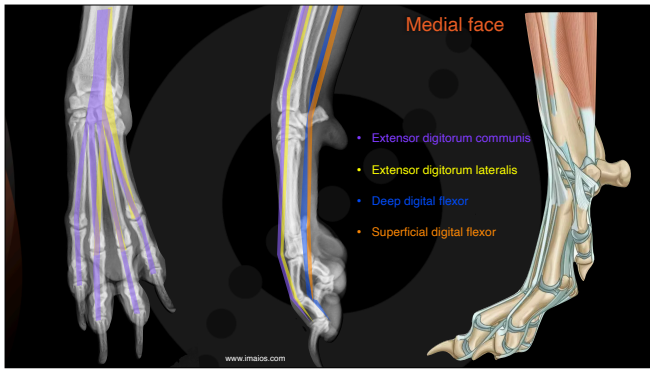

Dorsal face
A
B
A
B
AP
E R
ACL
E C
E L
UL
FCR
DFT
FCU
SFT
www.imaios.com


Dorsal face
Common digital extensor
Lateral digital extensor
Deep flexor
Superficial flexor
A
B
C
C
www.imaios.com


Dorsal face
Common digital extensor
Lateral digital extensor
Deep digital flexor
Superficial digital flexor
A
B
C
D
D
www.imaios.com


D view
Pa view
ML view
Lateral view
www.imaios.com


Palmar face
www.imaios.com


Medial face
Extensor digitorum communis
Extensor digitorum lateralis
Deep digital flexor
Superficial digital flexor
www.imaios.com


Thank you
Diagnostic Mindset
www.diagnosticmindset.com