

Morpho-functional approach of shoulder and elbow ultrasound in 12 scan planes

PART 2
Biceps-Subscapularis

  Diagnostic Mindset

Thank to www.imaos.com

Gilioia Spattini
DVM, PhD, DECVI

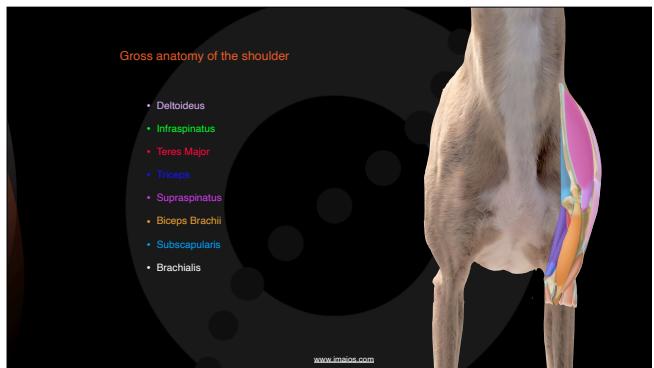

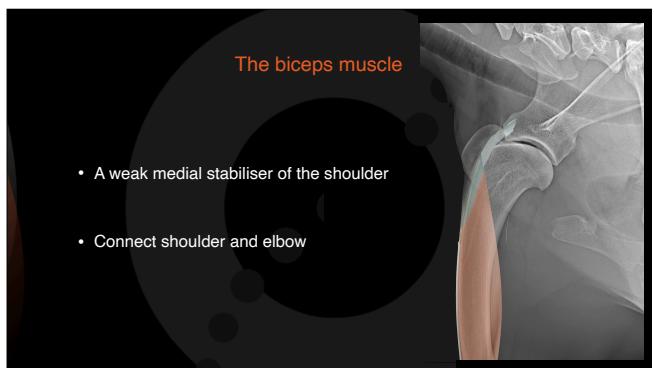

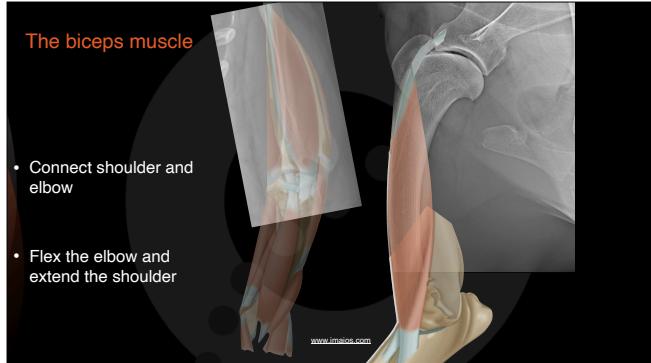

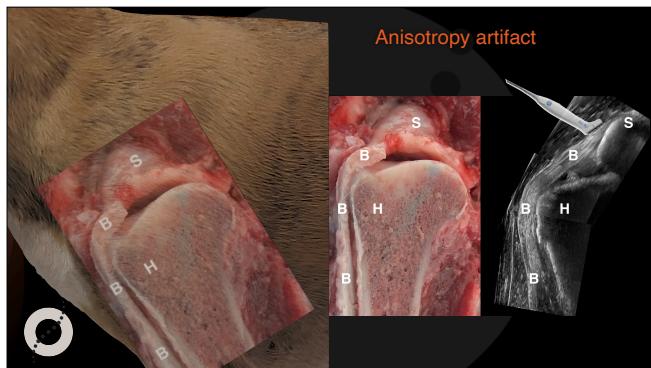

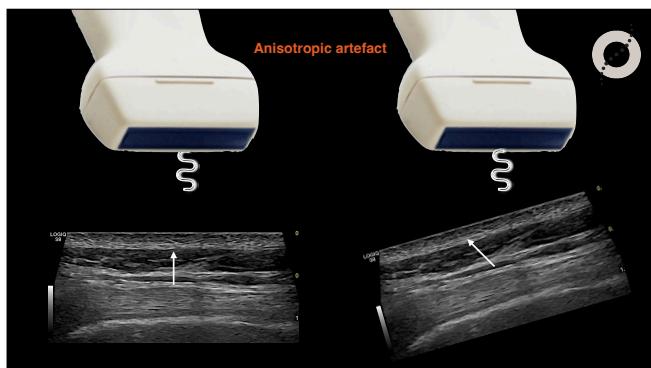

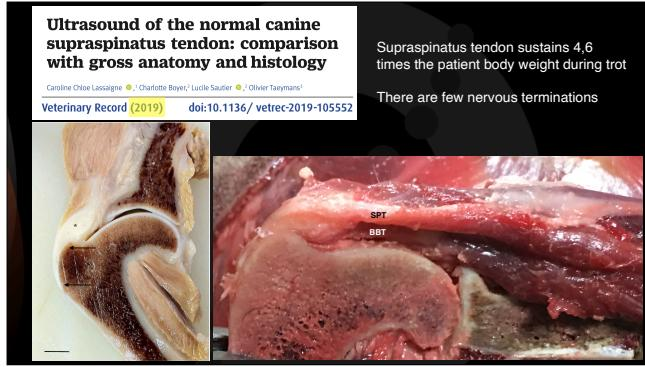

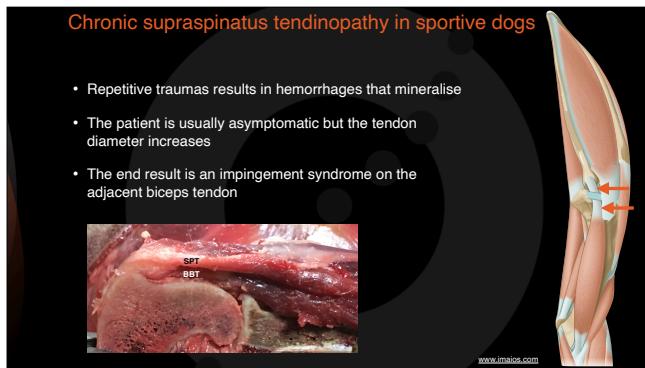

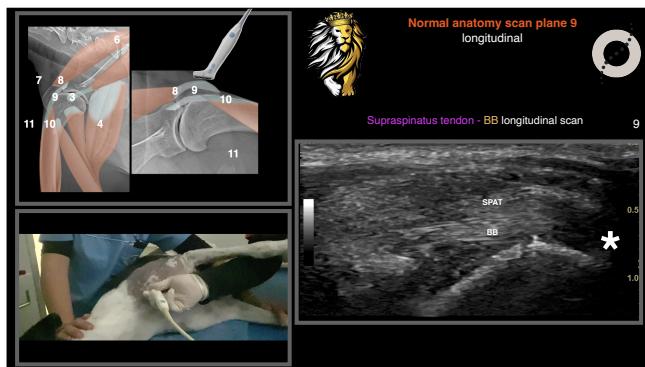

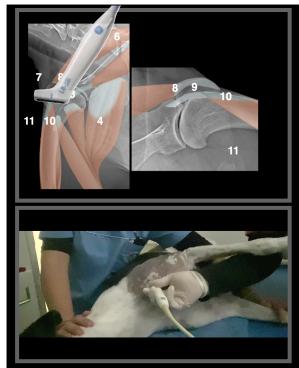

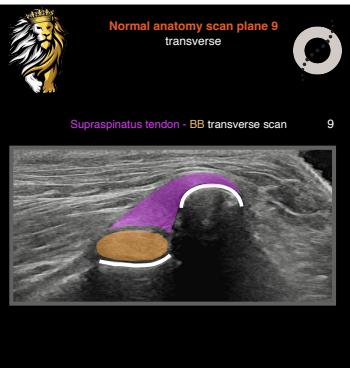

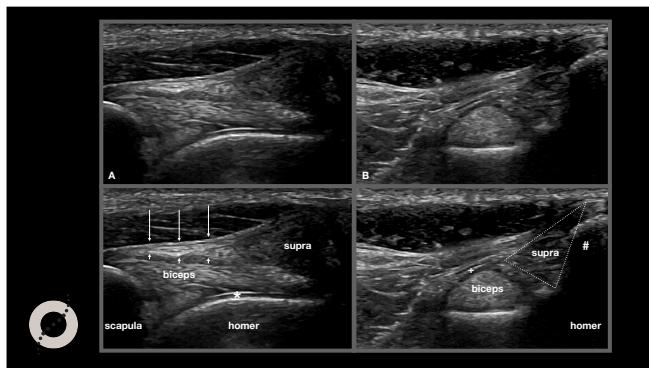

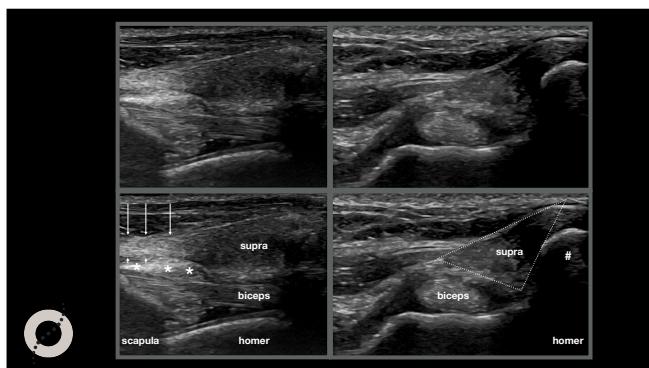

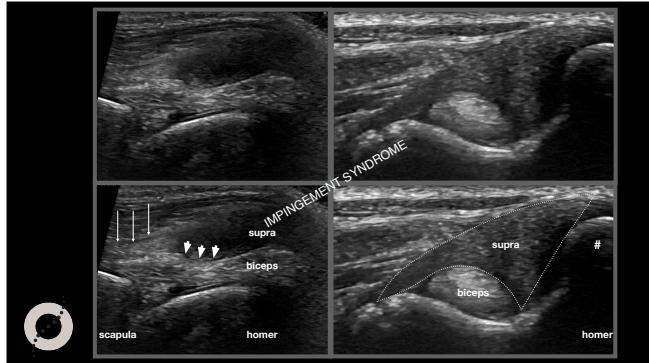

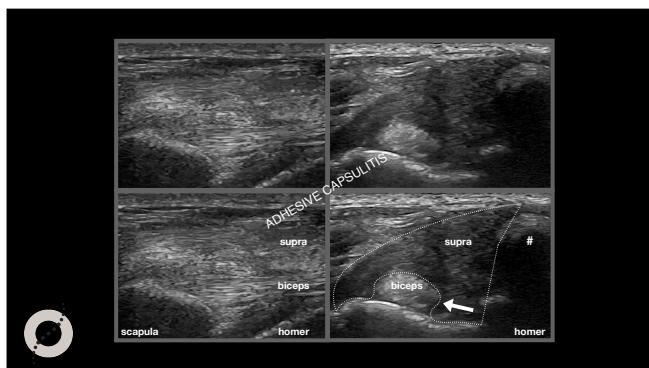

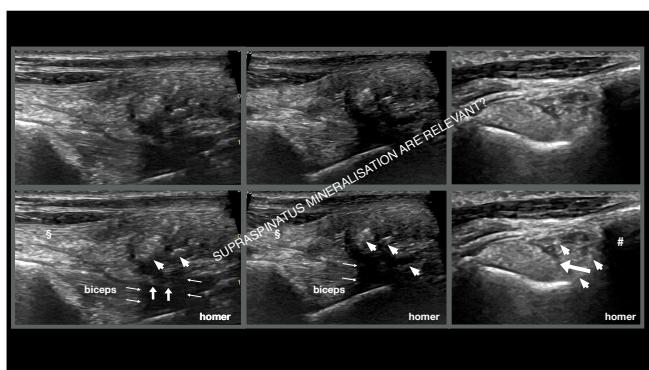

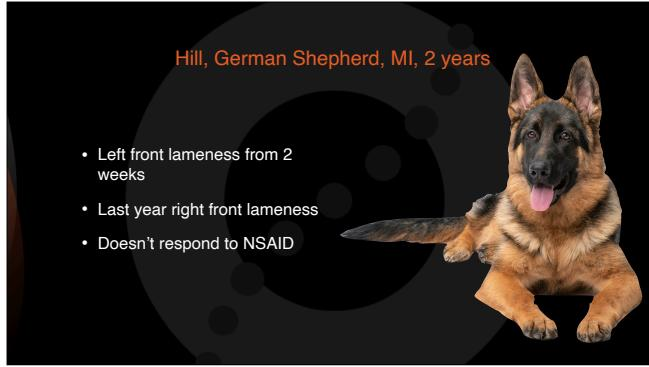

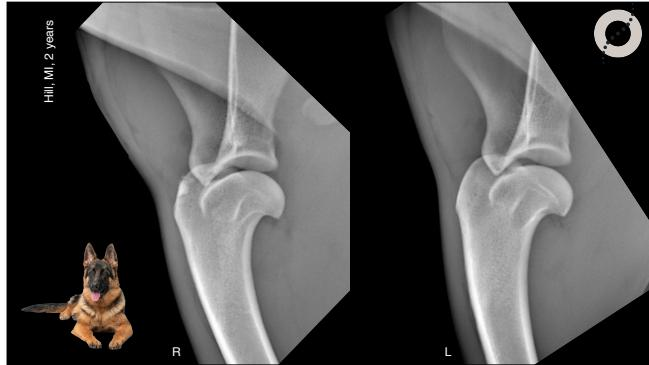

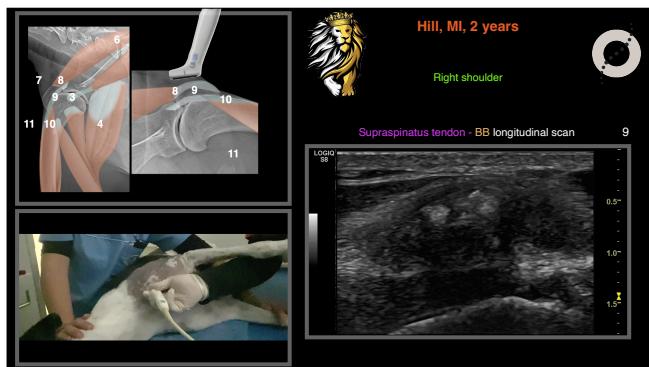

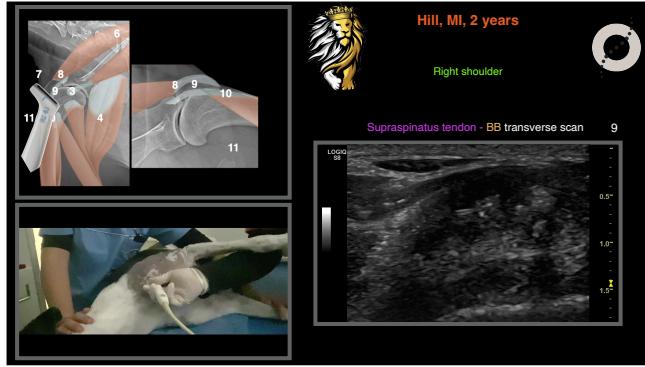

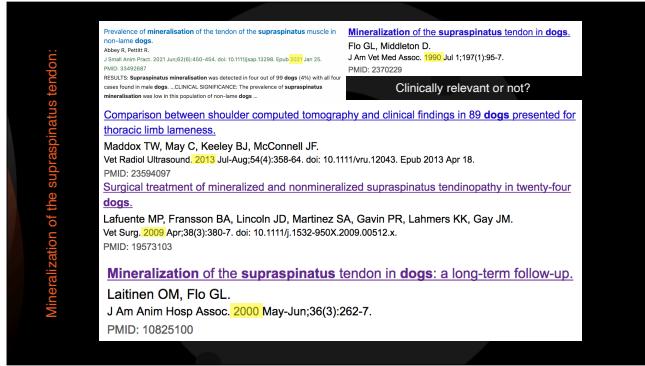

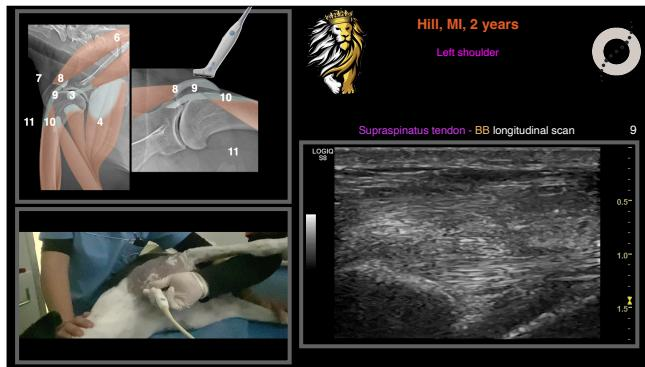

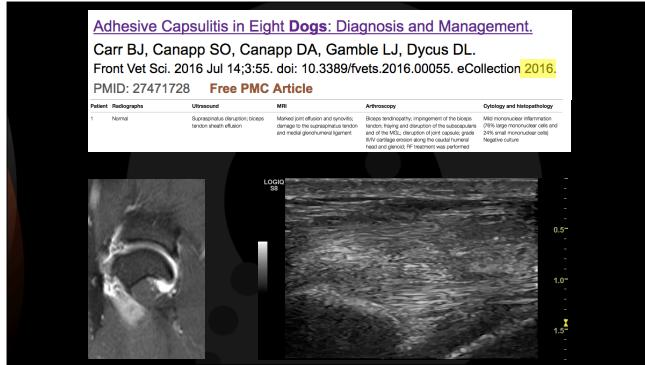

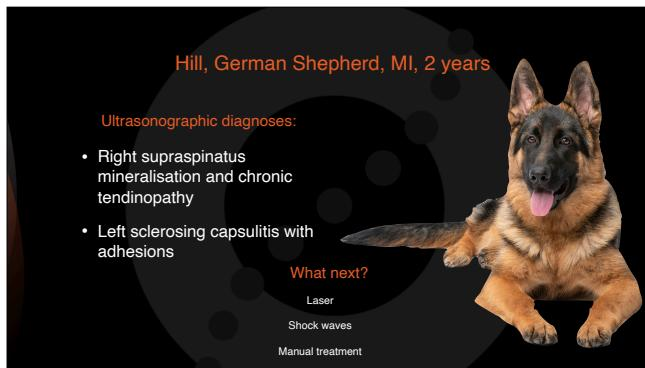

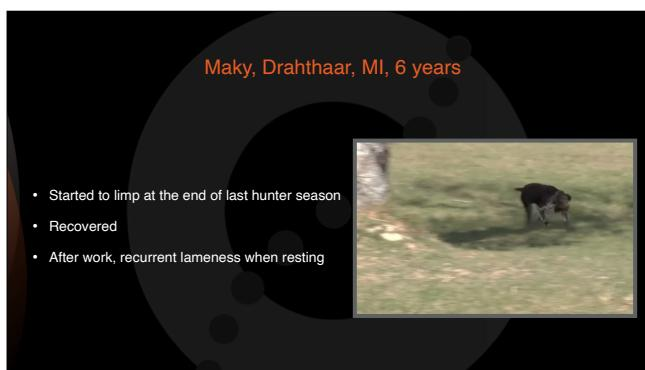

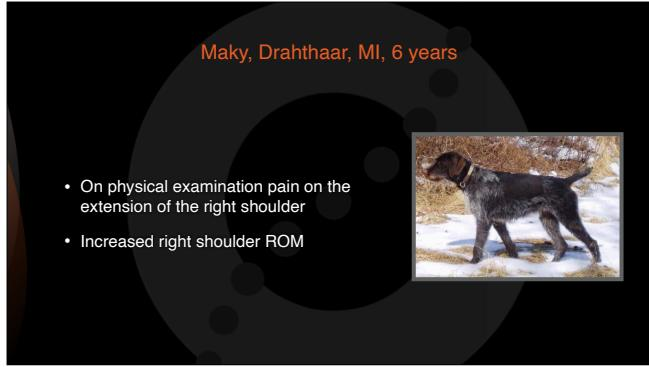

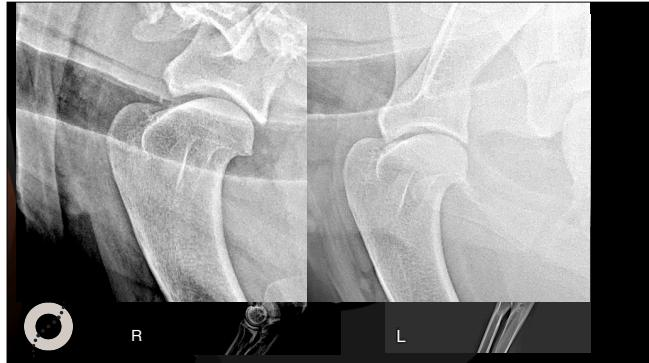

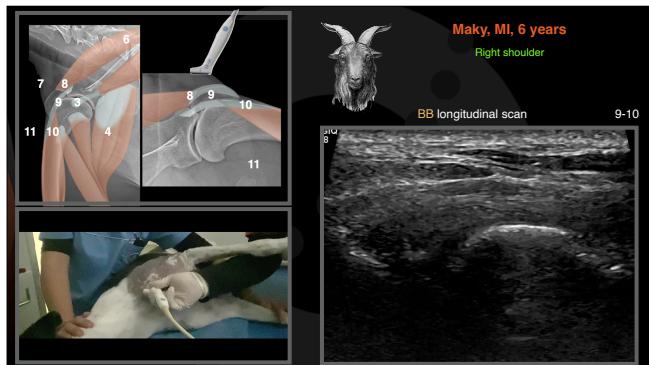

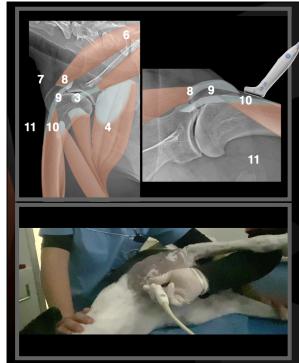

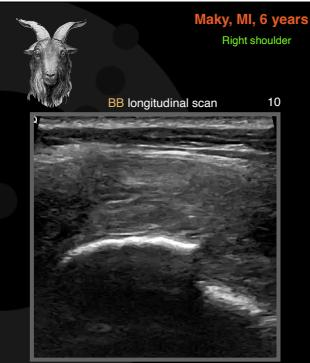

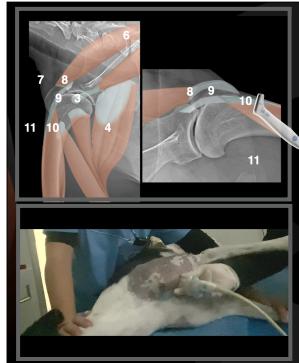

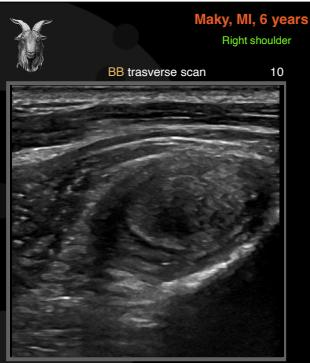

Maky, Drahthaar, MI, 6 years

Ultrasonographic diagnoses:

- Chronic and acute avulsion fracture of the right supraglenoid tubercle
- Partial right BB tendon avulsion
- Third degree tendinopathy right BB tendon

Conclusions

Consider right BB tendon resection

Consider consultation with a sport medicine specialist

A photograph of a brown Drahthaar dog standing in a snowy field.





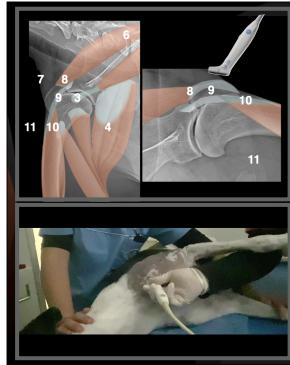

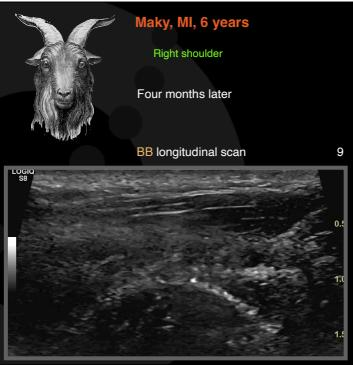

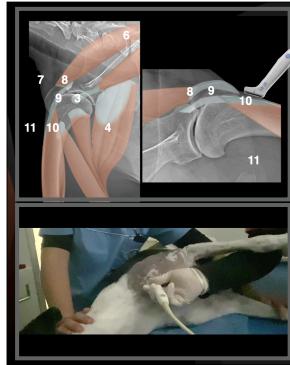

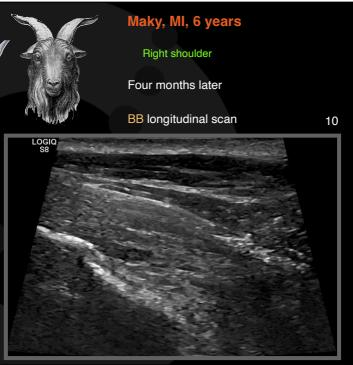

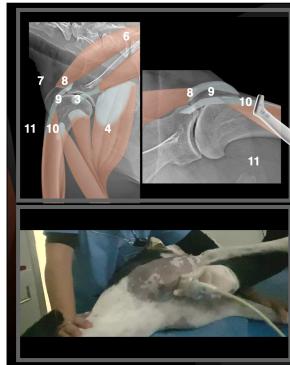

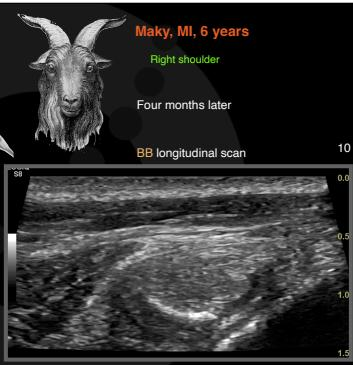

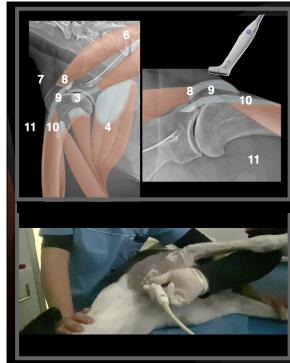

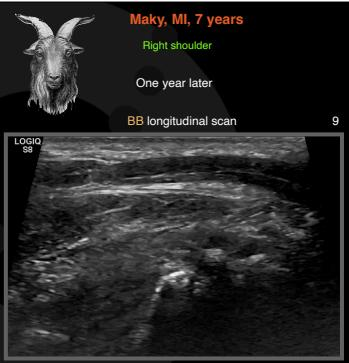

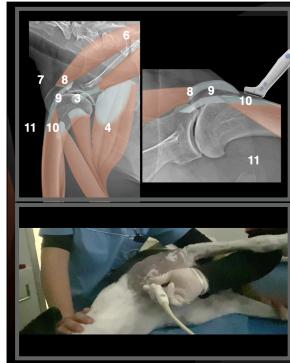

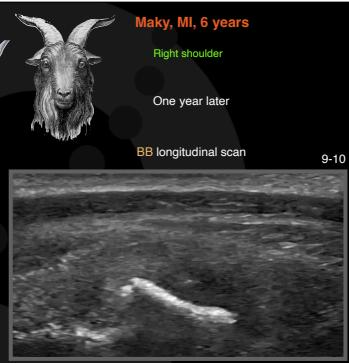

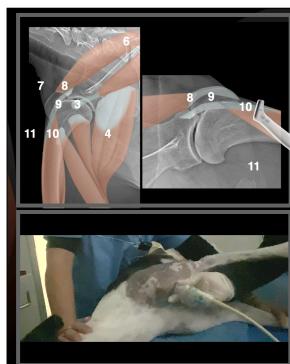

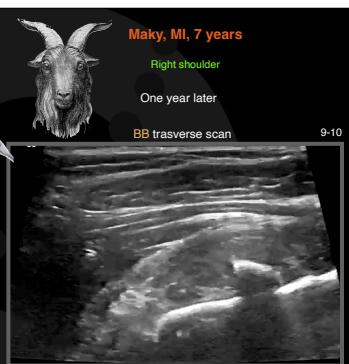

Maky, Drahthaar, MI, 6 years

Ultrasonographic diagnoses:

- Chronic third-degree tendinopathy BB tendon
- Tendinous mineralisation
- Moderate shoulder joint OA

Conclusions

He is doing fine

Follow up



Thank you



Diagnostic Mindset

www.diagnosticmindset.com