



Literature

PubMed

extensor digitorum longus avulsion

Advanced Create alert Create RSS User Guide

Save Email Send to

Sorted by Best match Display options

RESULTS BY YEAR

MY SEARCH FILTERS

RESULTS BY AUTHOR

ARTICLE ATTRIBUTES

ARTICLE TYPE

First Previous Page 1 of 1 Next Last

















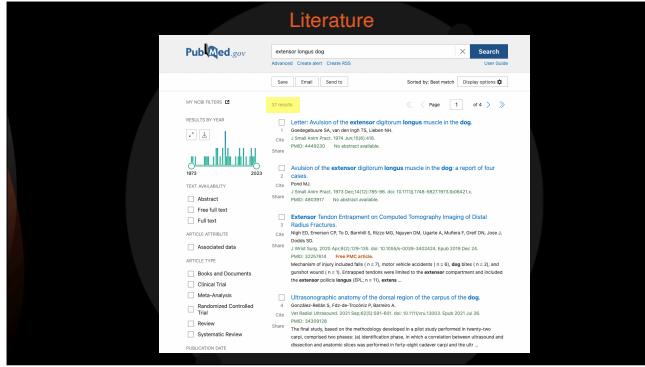

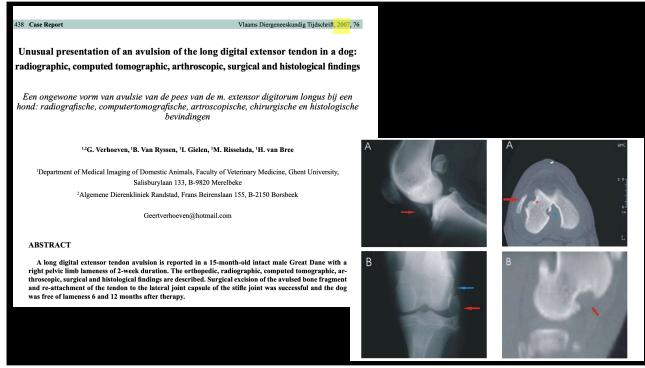

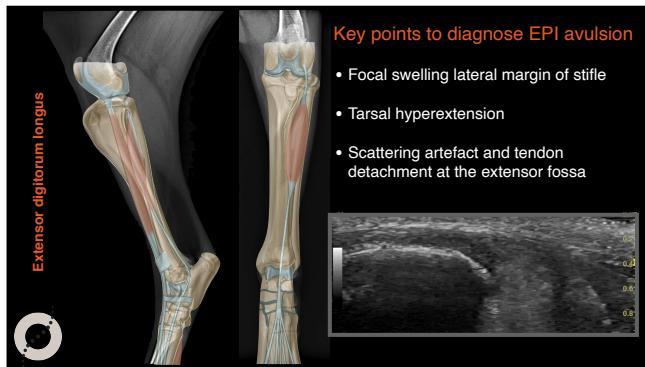

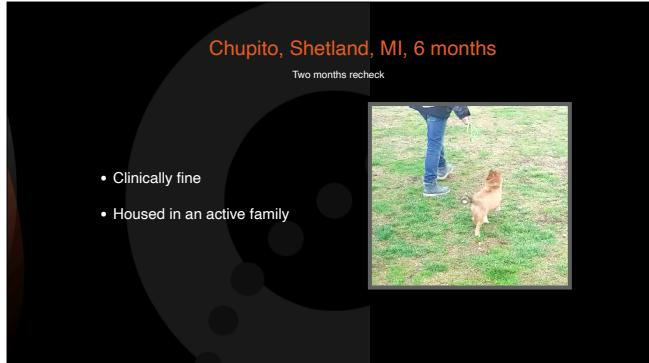

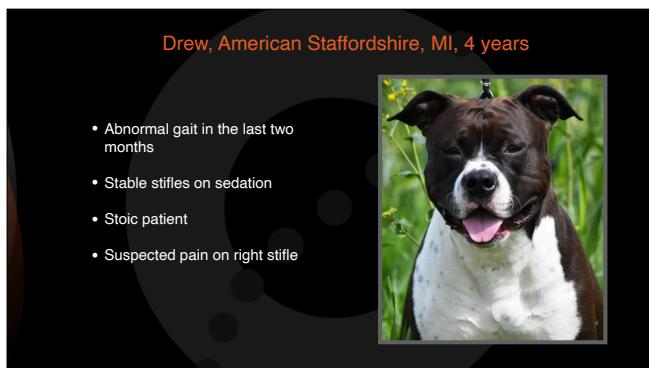

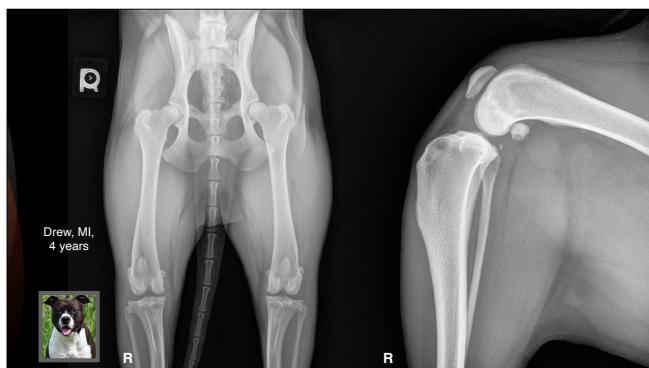

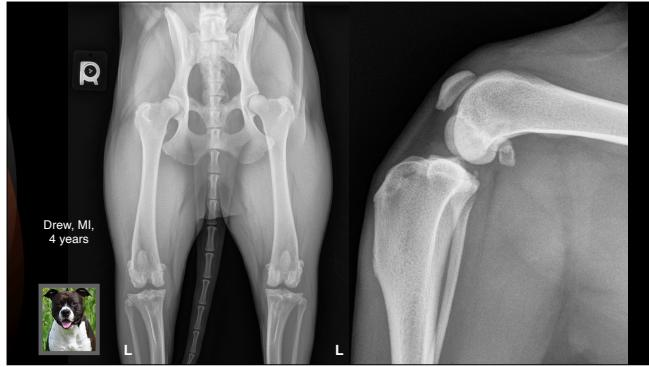

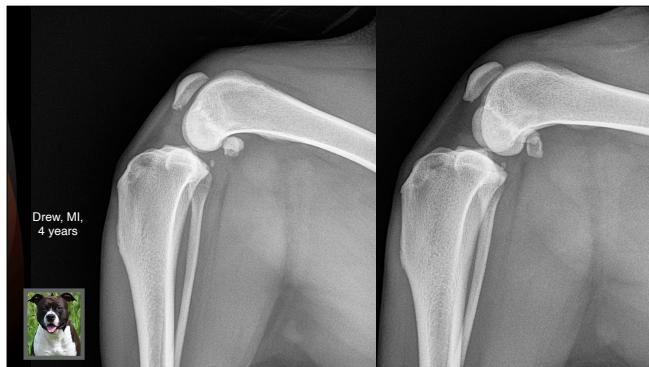

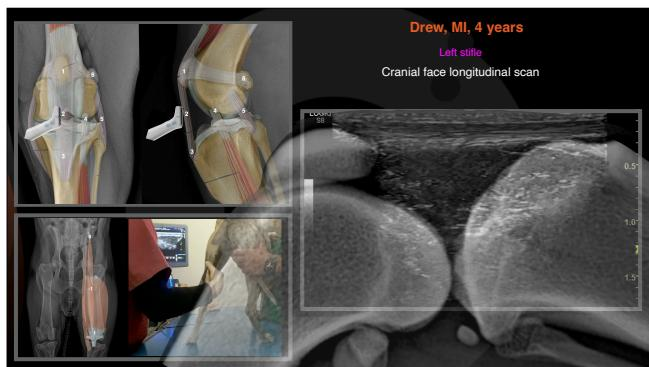

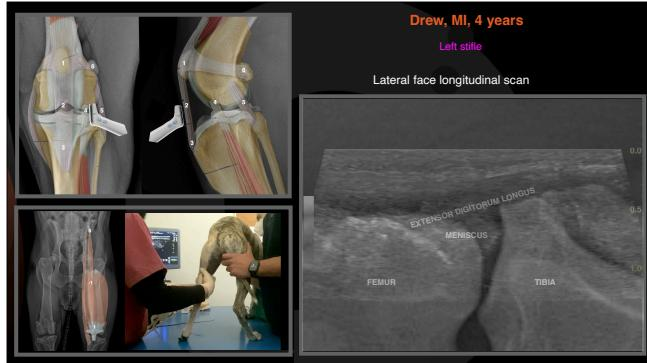

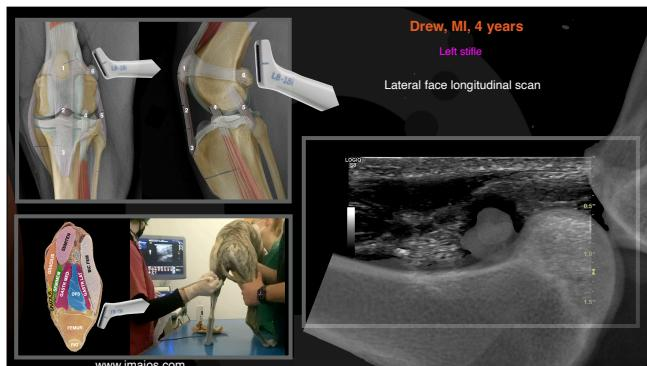

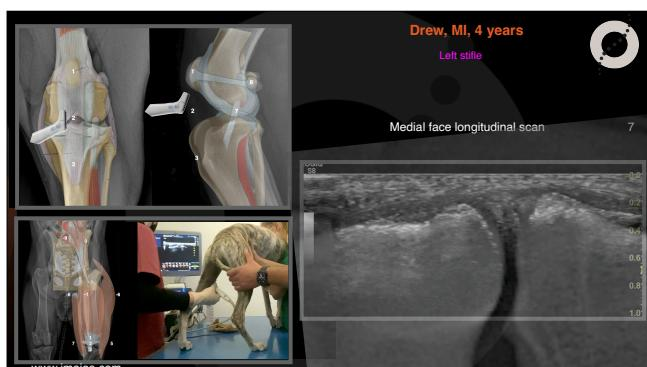

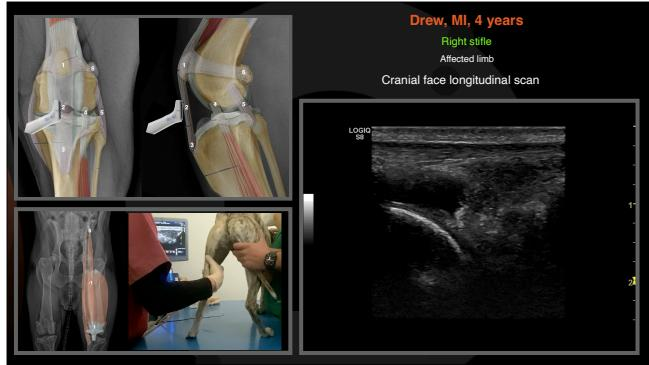

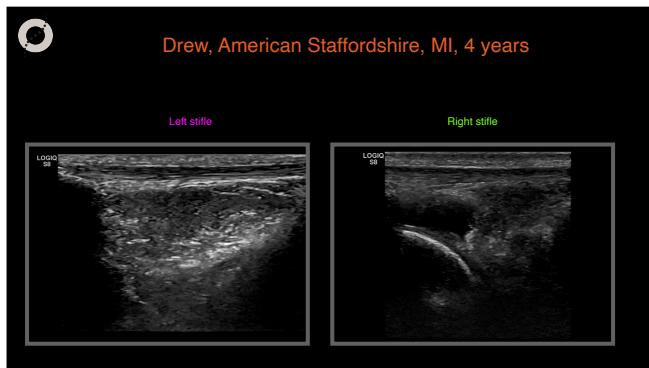

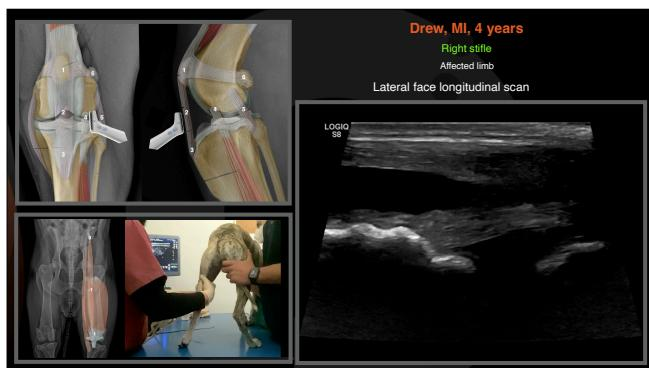

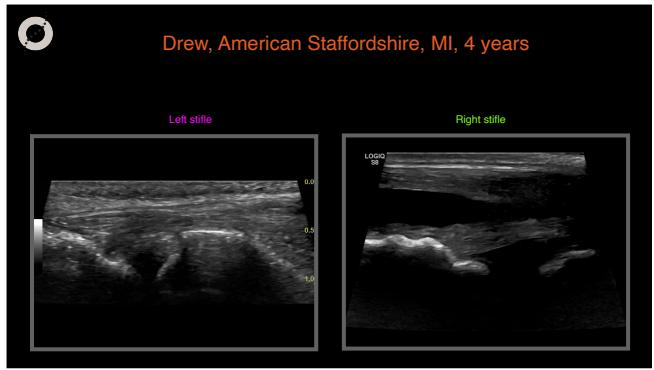

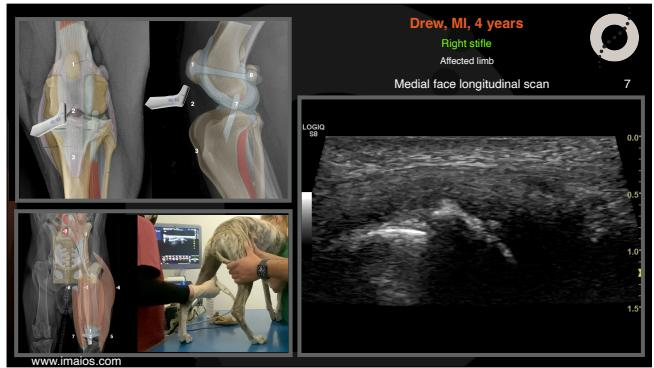

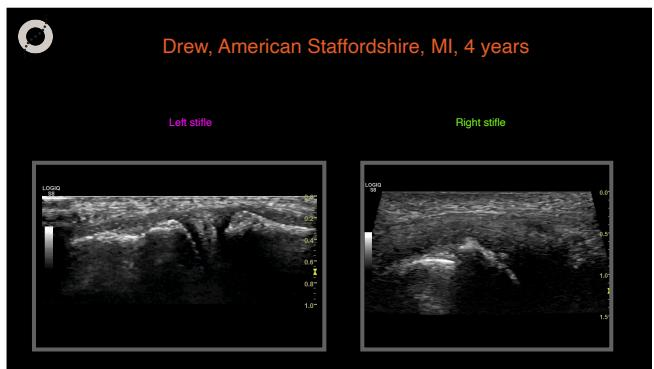

Drew, American Staffordshire, MI, 4 years

Ultrasonographic diagnoses:

- Right stifle effusion
- Distended right extensor digitorum longus
- Suspected medial meniscal tear



Conclusions:

- Partial CCL rupture and medial meniscus tear identified at surgery

US of the meniscus



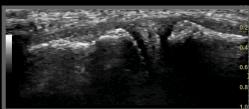

Comparison of ultrasonography and magnetic resonance imaging to arthroscopy for diagnosing medial meniscal lesions in dogs with cranial cruciate ligament deficiency



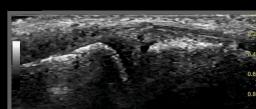

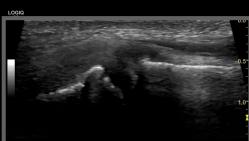

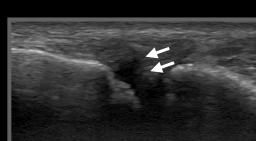

Thank you



Diagnostic Mindset

www.diagnosticmindset.com